

IMAGE IN SURGERY

M. Tripathi, S. Parshad, R.K. Karwasra

**Department of Surgery and Surgical Oncology, Pandit Bhagwat Dayal Sharma
University Of Health Science PGIMS, Rohtak, Haryana, India**

The following are images of an ulcero-proliferative growth on the scalp and a proliferative growth on the forearm occurring several years after the initial injury. The pathology was identified as being the same in both patients. What is the diagnosis and its management?



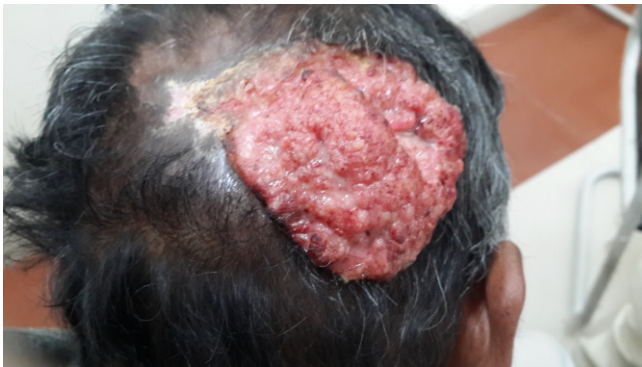

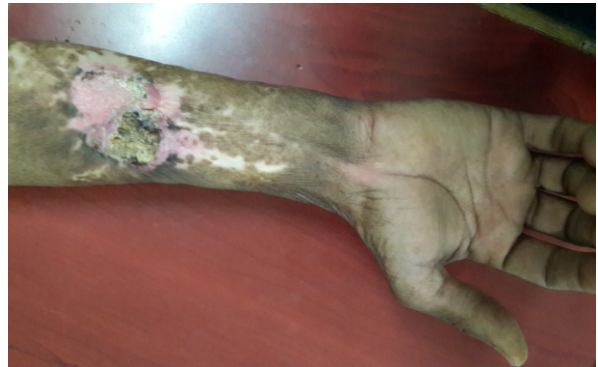

Answers on page 35